Wild Tiger Health Centre Information Sheet

Field Anaesthesia:

Photo: John Lewis

Anatomy of the Larynx

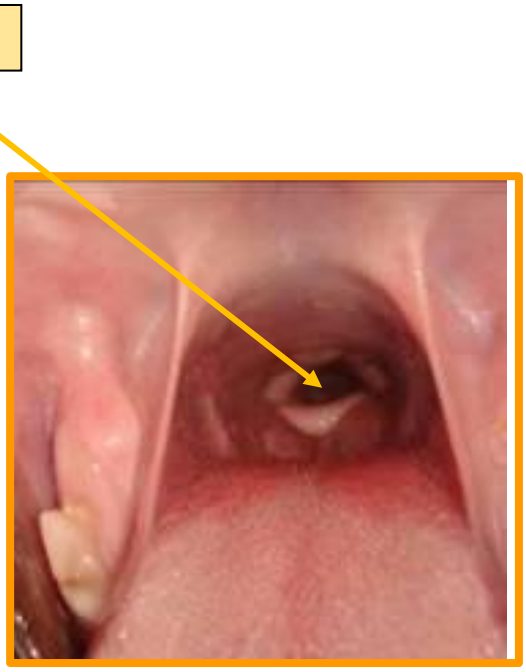

Photo: John Lewis

Further anatomical detail of the tiger's larynx can be seen in this post-mortem specimen:

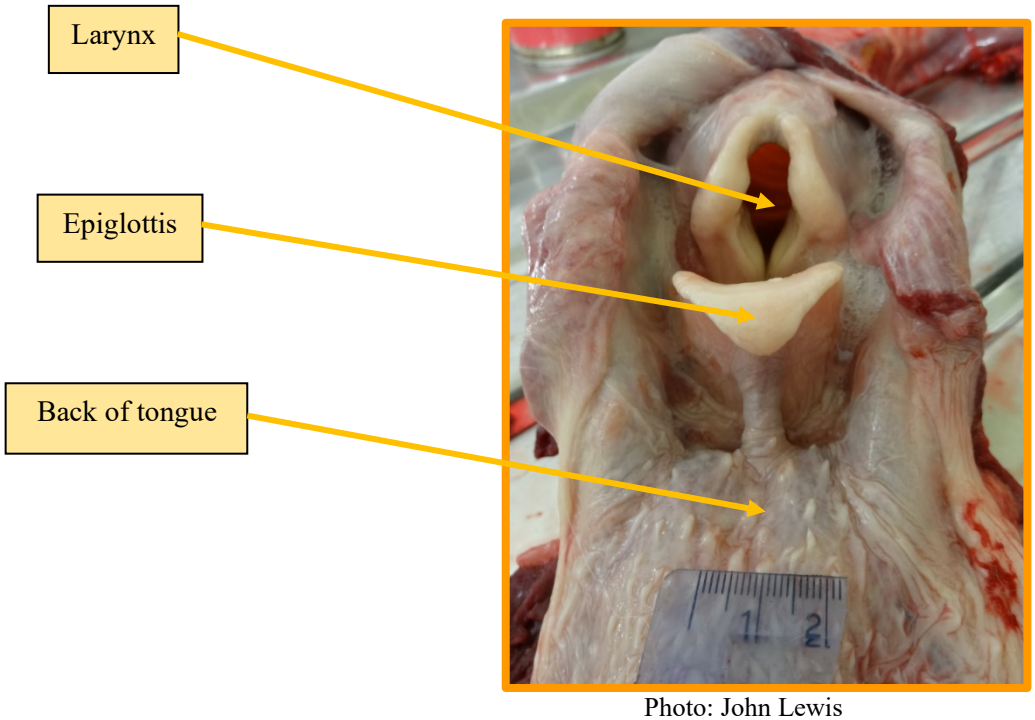

Photo: John Lewis